ZOP'S AUGUST ENT CAMP REPORT

The camp had a pleasure to be visited by the Ministry of Health's Director of Planning, Mr Natepe



Director of planning Mr Natepe on the leff of Dr Naufal, on his left is Dr Mkasha –the overall incharge of Ministry of Health –Pemba

In this camp:

- 88 patients were reviewed
- 12 patients operated.

Among those operated:

- 8 tosillectomy
- 1 adenoidectomy
- 1 antrochoanal polyp
- 1 skin papilloma
- 1 incisional biopsy -thyroid gland

The following are among the selected photos:

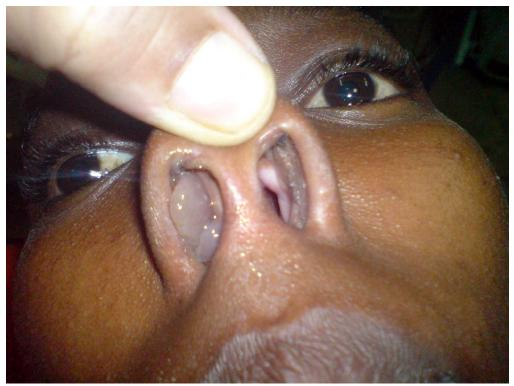

A patient with nasal mass (antrochoanal polyp) of 2 years. Presented with nasal obstruction and snoring

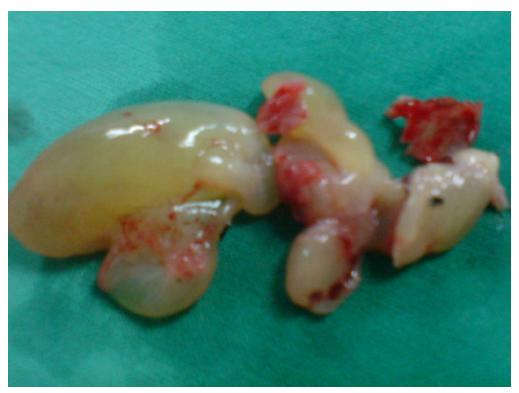

The polyp removed, it originated from the nose extending to the throat.

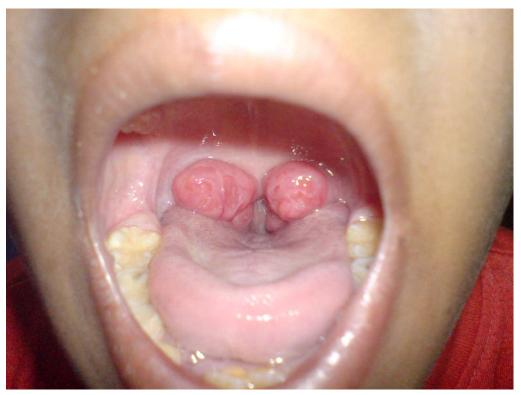

Child with hypertrophied tonsils causing difficult on feeding

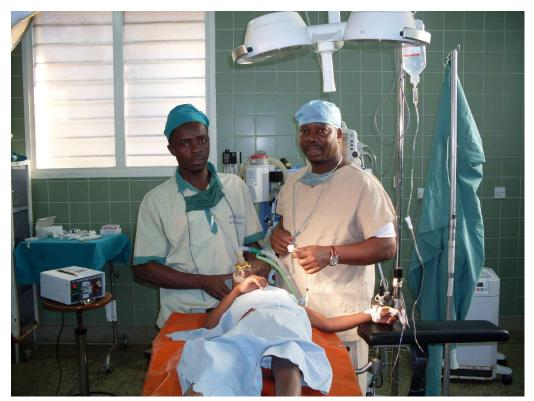

Dr Kassim –anaesthetist with theatre orderly, preparing the patient for surgery.

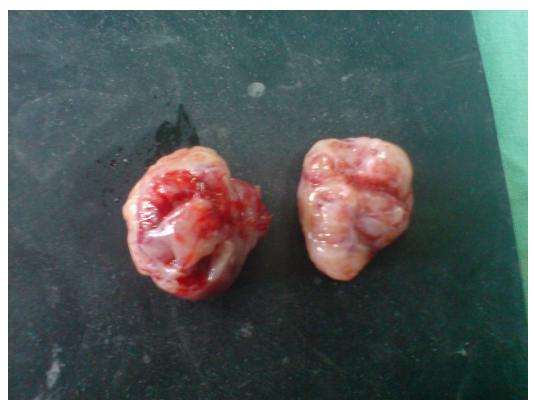

Removed tonsils

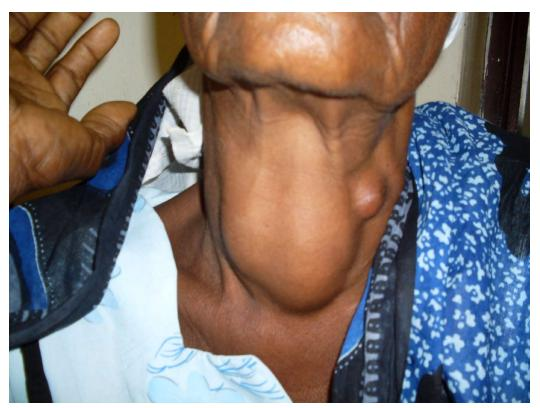

Goitre of 4 yrs

The camp was interrupted by 2 caesarean sections,

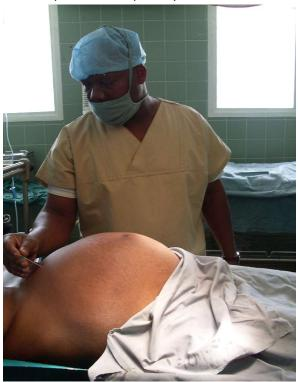

Dr kassim checking the spinal anaesthesia

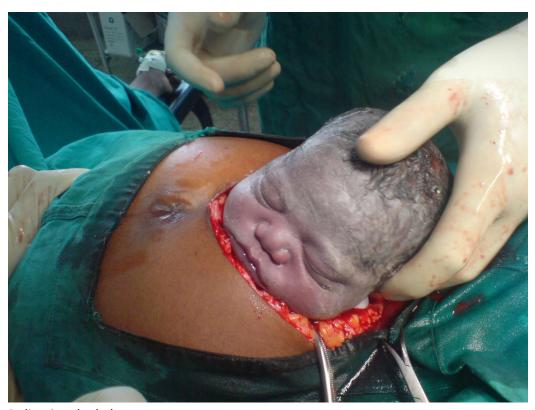

Delivering the baby

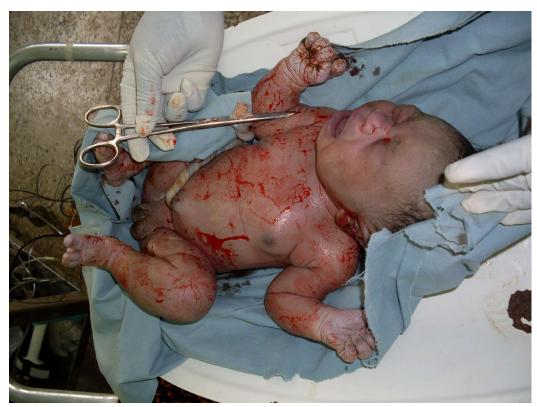

Delivered baby

Yours, naufal